

EMAY ECG Report

User: vincent, Male, 75yrs
Recorded Time: Dec 1, 2025 4:21:48 PM
Duration: 30s

Heart Rate: 115 bpm
Leads: 1
Result: Possible - Arrhythmia, Tachycardia, Accidental VPB

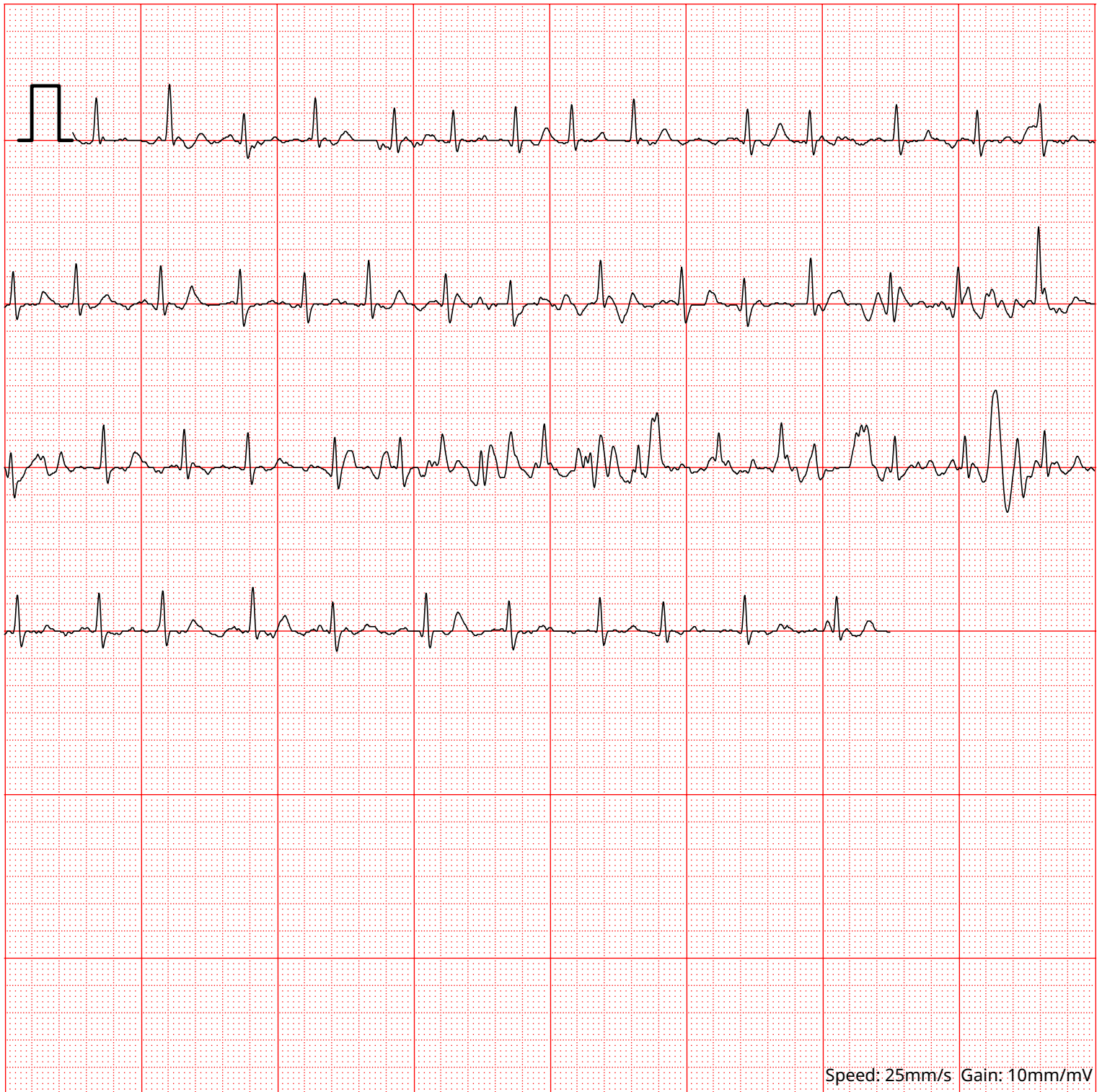

Remark: